

Pictorial Quiz

Sidra Sheikh¹, Dr. Mehwash Kashif²

Case scenario

A 50 years old man presented with a history of gingival swelling on right side of lingual surface at 3rd molar region. Extraction of 3rd molar done two weeks before but patient complaint of sharp protu-

berance on lingual aspect which is hurting his tongue. On radiographic examination no tooth remnant found while tooth socket is clean and processed to heal. Patient has no comorbidity.

What is your most probable diagnosis?



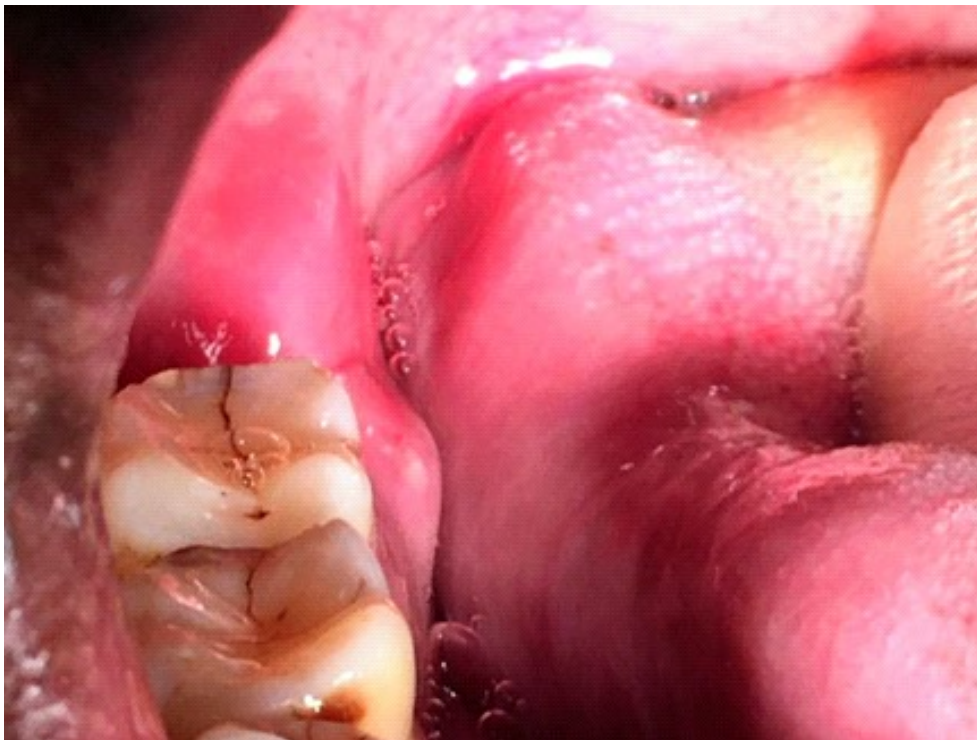

Answer of the pictorial quiz
Lingual Bone Protuberance

¹House Officer, Karachi medical and dental college.

²Head of Department, Karachi medical and dental college.

Correspondence: Dr. Sidra Sheikh,
Karachi medical and dental college
Email: sidrasheikh331@gmail.com