## **Pictorial Quiz**

## Uzma Fasih, Erum Shahid

A 29-year-old lady in her 3<sup>rd</sup> trimester was referred from the gynaecology department for eye examination as she was suffering from pre-eclampsia. She complained of headache and sudden decrease in vision in both eyes since a few days. On exami-

nation, visual acuity is counting fingers at 3 feet in both eyes. Pupillary reactions are sluggish. Anterior segment is normal. Her fundus photograph is given below which is similar for both eyes.

## What is the spot diagnosis?

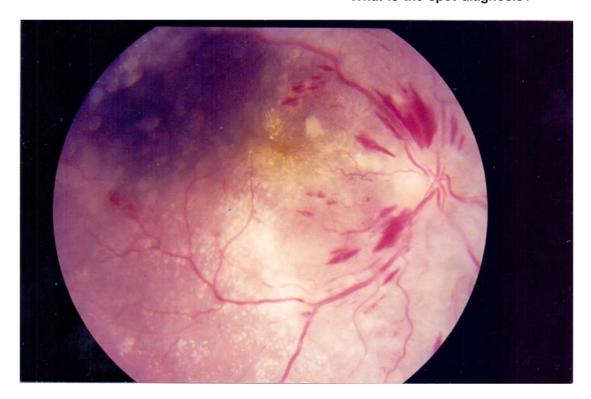

Fig. 1. Funduscopic findings

1,2 Department of Ophthalmology, Karachi Medical & Dental College & Abbasi Shaheed Hospital

Correspondence: Dr. Erum Shahid

Department of Ophthalmology, Karachi Medical and Dental College and Abbasi Shaheed Hospital

Email: drerum007@yahoo.com Date of Submission: 5<sup>th</sup> August 2017 Date of Acceptance: 2<sup>nd</sup> December 2017 Answer on Page 293