Pictorial Quiz

Erum Shahid¹, Uzma Fasih²

A 65-year-old male came in an eye OPD with the complain of progressing lower lid mass since 4 months. On examination, there was an ulcer with a central necrotic area, irregular margins and diffuse

thickening of lid. The lesion was excised and sent for histopathology. Based on history, clinical examination and histopathology slide. what is your diagnosis?

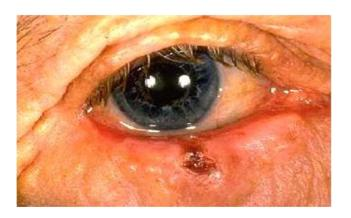

Fig. 1 Clinical presentation

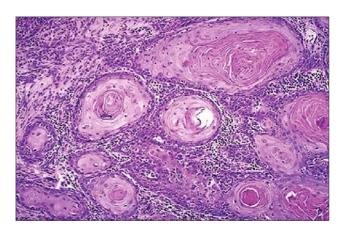

Fig. 2. Histopathology slide.

For Answer See Page: 67

Correspondence: Dr. Erum Shahid Department of Opthalmology Abbasi Shaheed Hospital, Karachi Email: drerum007@yahoo.com Date of Submission: 7th February 2018

Date of Acceptance:

^{1,2} Department of Opthalmology, Abbasi Shaheed Hospital, Karachi